

Figure 1

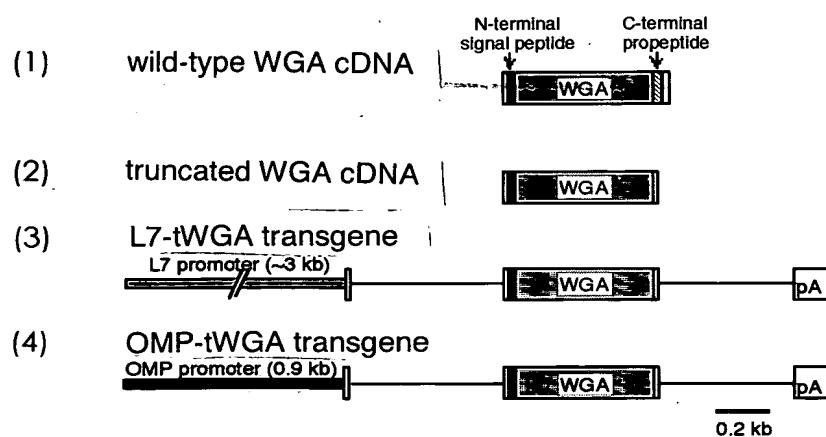

Figure 2

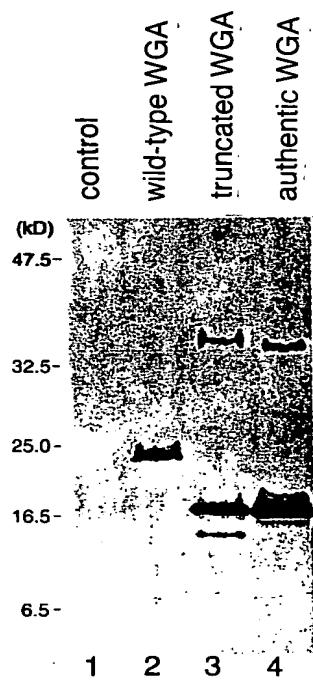

Best Available Copy

Figure 3



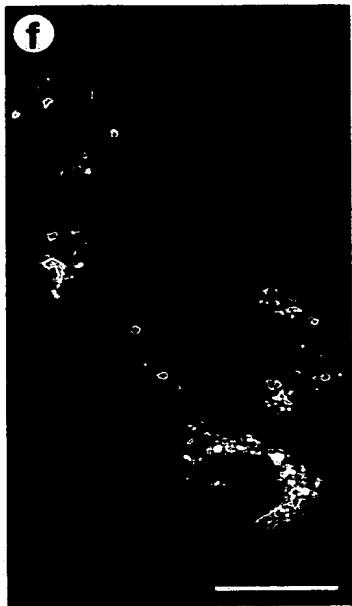

Figure 4



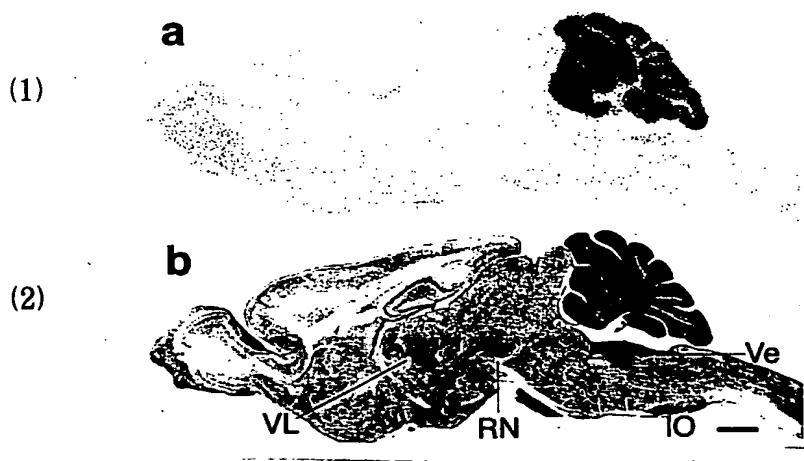

VL : thalamic ventrolateral nucleus

Ve : vestibular nucleus

RN : red nucleus

IO : inferior olivary nucleus

Figure 5



Figure 6

(1)

(2)

(3)



Best Available Copy

**Figure 7**



VL : thalamic ventrolateral nucleus

SC : superior colliculus

Ve : vestibular nucleus

Gi : gigant cellular reticular nucleus

RN : red nucleus

IO : inferior olivary nucleus

Figure 8



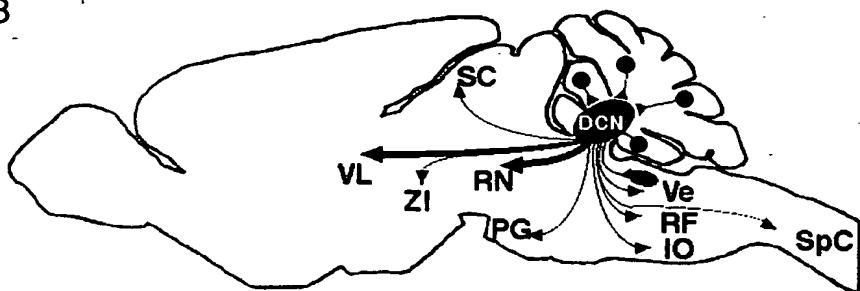

DCN : deep cerebellar nuclei

SC : superior colliculus

VL : thalamic ventrolateral nucleus

ZI : zona incerta

RN : red nucleus

Ve : vestibular nucleus

PG : pontine nuclei

RF : brain stem reticular formation

IO : inferior olfactory nucleus

SpC : spinal cord

Figure 9



VNN : vomeronasal nerve bundle

VNO : vomeronasal organ

VNE : vomeronasal epithelium

Best Available Copy

Figure 10

ON : olfactory nerves

OE : olfactory epithelium

VNN : vomeronasal nerve bundle

Figure 11



AOB : accessory olfactory bulb

Best Available Copy

Figure 12

Figure 13



Best Available Copy

Figure 14

Figure 15



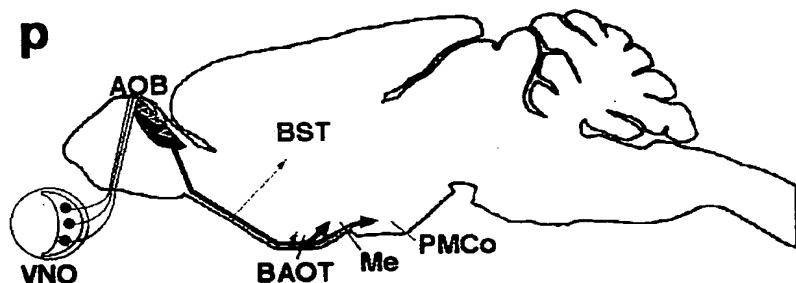

AOB : accessory olfactory bulb

BST : bed nucleus of stria terminalis

VNO : vomeronasal organ

BAOT : bed nucleus of accessory olfactory pathway

Me : medial amygdaloid nucleus

PMCo : posteromedial cortical amygdaloid nucleus

**Best Available Copy**